

Donor cornea prepared for penetrating keratoplasty (PK) transplantation

Category(ies): Cornea

Contributor: Chase Liaboe, [Jesse Vislisel, MD](#)

Photographer: Chase Liaboe

This donor cornea has been prepared for penetrating keratoplasty (PK) and placed in storage media. [Read the related article](#) for more information regarding the selection and preparation of tissue for corneal transplantation.



EyeRounds.org

donor cornea has been prepared for penetrating keratoplasty (PK)

Image Permissions:



Ophthalmic Atlas Images by [EyeRounds.org](#), [The University of Iowa](#) are licensed under a [Creative Commons Attribution-NonCommercial-NoDerivs 3.0 Unported License](#).



Related Articles



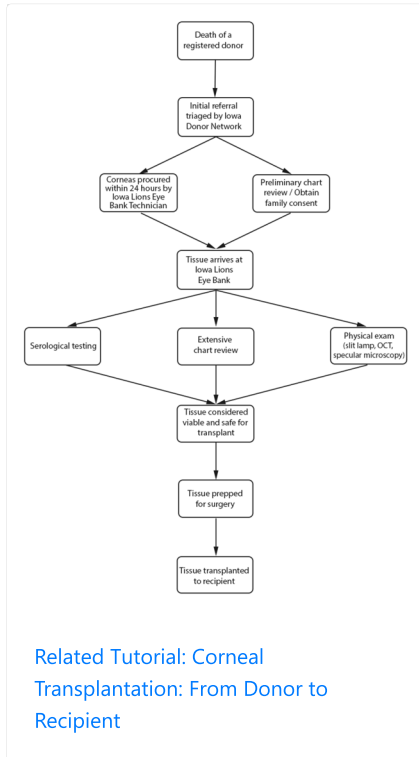

Address

University of Iowa
Roy J. and Lucille A. Carver College of Medicine
Department of Ophthalmology and Visual Sciences
200 Hawkins Drive
Iowa City, IA 52242

[Support Us](#)

Legal

Copyright © 2019 The University of Iowa. All Rights Reserved
[Report an issue with this page](#)
[Web Privacy Policy](#) | [Nondiscrimination Statement](#)

Related Links

[Cataract Surgery for Greenhorns](#)
[EyeTransillumination](#)
[Gonioscopy.org](#)
[Iowa Glaucoma Curriculum](#)
[Iowa Wet Lab](#)
[Patient Information](#)
[Stone Rounds](#)
[The Best Hits Bookshelf](#)

EyeRounds Social Media

Follow



[Receive notification of new cases, sign up here](#)
[Contact Us](#)
[Submit a Suggestion](#)